

18F FDG 18F CHOLINE 18F FTL 18F NAF 18F FET 18F FPSMA 18F FDOPA

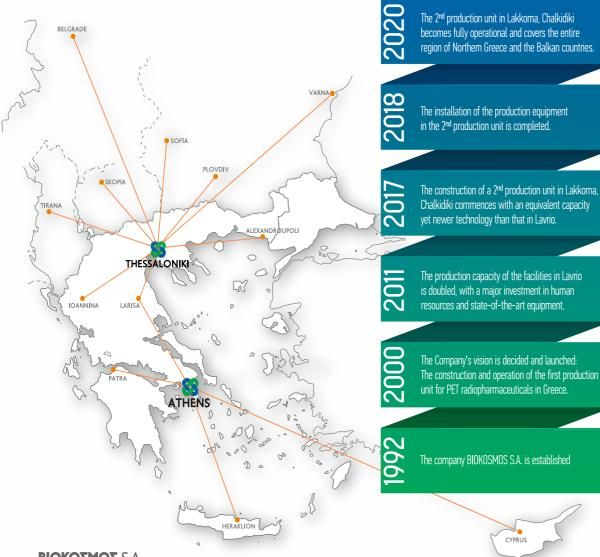

ΒΙΟΚΟΣΜΟΣ S.A.







Lakoma Industrial Area

www.biokosmos.eu

ISSN 1790-5427

Hellenic Journal of Nuclear Medicine

Volume 24 • Number 2 • May-August 2021

Indexed/abstracted by: MEDLINE, Science Citation Index Expanded, Journal Citation Reports/Science Edition, EMBASE, Thomson-Reuters and Scopus Info and Index Copernicus. Listed by the International Centre for Scientific Research-



The first hellenic journal of nuclear medicine

Impact factor: 0.982

Original Articles: Accuracy of hepatobiliary scintigraphy and added value of SPECT/CT versus planar imaging for diagnosing biliary atresia. T.B. Andersen, R. Aleksyniene et al.

- Myocardial perfusion SPECT as a potential mediator on circulating chromogranin A in patients with old myocardial infarction. X. Xourgia, S. Tsiouris et al.

Research Articles: Is SUVmax a useful marker for progression-free survival in patients with metastatic GEP-NET receiving ¹⁷⁷Lu-DOTATATE therapy? F. Teker, U. Elboga

- 18F-FDG PET/CT for assessing of disease activity of idiopathic inflammatory myopathies. A systematic review and meta-analysis. K. Kim, S. J. Kim Case Reports: Pancreatic metastasis from papillary thyroid carcinoma: Case report and literature review. R. Stein. T. S. Harmon et al.
- MRI and ¹⁸F-FDG PET/CT findings of a giant cell tumor of the tendon sheath of the knee joint (pigmented villonodular synovitis): A case report and literature review. X. Liu, H. Xu et al.

Images: Heterogeneous radioiodine uptake in breast fibroadenoma: A case report. L. Cao, F. Yang et

- 108 Thymic MALT lymphoma mimicking parathyroid adenoma uptake on 99mTc-MIBI parathyroid scintigraphy. F. Yang, Z. He et al. 157
- HER-2 breast cancer treatment induced medi-114 astinal sarcoid like reaction depicted on ¹⁸F-FDG PET/CT. E. Panagiotidis, A. Paschali et al. 159
- Unusual unilateral renal mass with pulmonary multiple nodules as the initial presentation of granu-122 Iomatosis with polyangiitis. H. Dai, F. Li et al.
- Primary diffuse large B-cell lymphoma of seminal vesicles detected by ¹⁸F-FDG PET/CT. W. Gong,
- 132 X. Yang et al. - Whole body planar and 3D quantitative imaging after 177Lu-DOTATATE on CZT SPECT/CT de-
- 140 vice with MEHRS collimator. First report. E. Deshayes, C. Fersing et al.